ASIAN JOURNAL OF PHARMACEUTICAL AND CLINICAL RESEARCH



**Research Article** 

# FUNCTIONAL AND RADIOLOGICAL OUTCOME OF TIBIAL PLATEAU FRACTURES MANAGED WITH INTERNAL FIXATION

# M LAKSHMI NARAYANA\*, K NAGARAJU

Associate Professor, Department of Orthopaedics, Government Medical College, Nalgonda, Telangana, India. Email: mitta.l.narayana@gmail.com

Received: 22 May 2022, Revised and Accepted: 30 June 2022

# ABSTRACT

**Objectives:** Tibial plateau fractures constitute a wide spectrum of severity from simple to complex fracture patterns. Treatment methods such as internal fixation and hybrid external fixation are commonly administered with specific limitations. The present study was designed to evaluate radiological and functional outcome of tibial plateau fractures managed with internal fixation.

**Methods:** Thirty-six cases with tibial plateau fractures above 21 years were recruited. All the study cases were managed with open reduction and internal fixation. The post-operative follow-up was continued till 6 months with proper clinicoradiological evaluation to check range of motion, reduction loss, and fracture union. The functional outcome was assessed by Oxford Knee Society score and operative outcome was assessed by modified Rasmussen clinical and radiological criteria.

**Results:** Functional outcome assessed by Oxford Knee Society score showed both excellent and good outcomes in 91.67% of cases cumulatively. Clinical outcome by modified Rasmussen assessment criteria reported excellent outcome in 33.33%, good in 44.44%, fair in 13.88%, and poor in 8.33%. Radiological outcome was excellent in 16.6%, good in 63.88%, fair in 11.11%, and poor in 8.33%.

**Conclusion:** The post-operative functional, clinical, and radiological outcomes indicate that open or closed reduction and internal fixation had gained excellent results and are effective modalities in the management of tibial plateau fractures.

Keywords: Tibial plateau fractures, Internal fixation, Knee Society score, Modified Rasmussen assessment criteria.

© 2022 The Authors. Published by Innovare Academic Sciences Pvt Ltd. This is an open access article under the CC BY license (http://creativecommons.org/licenses/by/4.0/) DOI: http://dx.doi.org/10.22159/ajpcr:2022v15i8.45274. Journal homepage: https://innovareacademics.in/journals/index.php/ajpcr

#### INTRODUCTION

Tibial plateau fractures are also articular fractures due to high-energy trauma and result in severe functional defect of major weight-bearing joint of the body [1]. It accounts for 1% of fractures in adults with male predominance (62%) [2]. The prevalence of tibial plateau fractures is increasing in elderly cases aged between 40 and 60 years due to low-energy falls [3]. The optimal treatment option is still ongoing debate because inappropriate management can lead to post-operative adverse conditions such as non-union, delayed union, infection, arthrosis, and dermal necrosis [4-6].

The treatment goals of tibial plateau fractures are to restore anatomic reduction of fractured contents while providing stability and range of motion, joint stability, and early recovery of joint movements and weight-bearing [7,8]. For less to moderate grade fractures, open or closed treatment methods are ideal and for severe tibial plateau fractures (type V and type VI), open reduction and internal fixation, closed reduction with percutaneous screw fixation, wire-guided cannulated screw, conservative methods, ligamentosis, and minimal invasive plating techniques have been suggested [9]. However, external fixator often led to permanent joint stiffness due to early range of motion and internal fixation leads to devascularization at fracture site, thus diminishes the recovery [10]. Even though open reduction and internal fixation was widely accepted modality in the treatment of tibial plateau fracture. In this regard, the present study was aimed to evaluate radiological and functional outcome of tibial plateau fractures managed with internal fixation.

#### METHODS

Thirty-six cases with tibial plateau fractures were recruited for this prospective study that conducted at the Department of Orthopaedics, Government Medical College and Hospital, Nalgonda, from January2020

to December 2021. Cases with unstable and closed tibial fractures and willing to participate were included in the study. Cases with skeletal deformities, open tibial fractures, pathological fractures, fractures to femur and foot skeleton, vascular injuries, open growth plate, and not willing to participate were excluded from the study. Written informed consent was obtained from all the study participants and study protocol was approved by the Institutional Ethics Committee. Tibial plateau fractures were classified according to Schatzker staging system [11].

# Classification of tibial fractures according to Schatzker staging system

Fracture type	Condition
Туре І	Wedge-shaped pure cleavage fracture
Type II	Pure cleavage fracture with a depressed component
Type III	Pure central depression
Type IV	Medial tibial plateau fracture with depressed component
Type V	Lateral and medial tibial plateau fractures
Type VI	Discontinuity of metaphysis and diaphysis.

Surgical procedure: The details of general, clinical, and radiological examination were obtained. Surgical procedure was conducted under C-arm control. All the study cases were managed with open reduction and internal fixation. Different methods such as ORIF with buttress plate, ORIF with buttress plate and bone grafting, percutaneous cancellous screw fixation, and locking compression plate were administered. Ipsilateral iliac crest was utilized for bone graft. After operative procedure, cases were immobilized with compression bandage and advised static quadriceps exercises for 3 weeks. Passive range motions were continued for next preceding 3 weeks. The post-operative follow-up was continued till 6 months with proper clinicoradiological evaluation to check range of motion, reduction loss, and fracture union. The functional outcome was assessed by Oxford Knee Society score and

operative outcome was assessed by modified Rasmussen clinical and radiological criteria [12,13].

### Oxford knee society score

Grading	Score
Excellent	80-100
Good	70-79
Fair	60-69
Poor	<60

Modified Rasmussen's clinical and radiological criteria

Grading	Score
Excellent	28-30
Good	24-27
Fair	20-23
Poor	<20

#### Statistical analysis

Descriptive statistics were used to express categorical variables and continuous variables were represented in mean and SD.

#### RESULTS

Among the 36 cases, majority were between 31 and 50 years (88.89%) of age with more male participants (58.33%). Ten cases were managed with ORIF with buttress plate, eight cases with ORIF with buttress plate and bone grafting, 13 cases with percutaneous cancellous screw fixation, and five cases with locking compression plate.

Road traffic accidents (66.67%) were the common cause of injury followed by falling from height (27.78%) and injuries due to assault (5.55%). Leftsided fractures (52.78%) were commonly observed with mean time from injury to surgery which was 3.45 days (Tables 1-4). According to Schatzker staging system, majority cases had type II fractures (27.70%) followed by type V (19.40%) and type I (16.60%) (Graph 1).

#### DISCUSSION

Management of tibial plateau fractures remains a challenging task for orthopedic surgeons concerning to restoration of normal anatomy, function, and range of movement [14]. Open reduction and internal fixation is effective treatment modalities for successful outcomes with few reported flaws [15-17]. The present study included 36 cases above 21 years of age. The road traffic accidents were reported to be predominant cause of fractures, with mean time from injury to surgery which was 3.45 days.

#### Table 1: Demographic details of study participants

Demographic parameters	Total number of cases (n=36)		
	Frequency	Percentage	
Age (in years)			
21-30	03	8.33	
31-40	08	22.22	
41-50	15	41.67	
51-60	09	25	
>60	01	2.78	
Gender			
Male	21	58.33	
Female	15	41.67	
Mode of injury			
Falling from height	10	27.78	
Road traffic accidents	24	66.67	
Assault	02	5.55	
Side of injury			
Right side	17	47.22	
Left side	19	52.78	
Mean time from injury to surgery	3.45±0.66		

Manidakis et al. found 15.2% of superficial infection rate, 9.6% of deep infection, and 3.9% of septic arthritis [7]. Khatri et al. reported superficial wound infections in 9.2% and deep infection in 4.6% [14]. Jagdev et al. noticed post-operative superficial infection in 8.69% of cases [16]. Angelo et al., on tibial fractures managed with internal fixation, reported that 5.3% of cases had wound infection [18]. Ahearn et al. reported 13% of overall superficial infection rate and 2% of deep infection rate [19]. Canadian Orthopaedic Society reported high rate of superficial (17%) and deep infection (13.8%) [20]. Ochen et al. reported 20% of overall infection rate including superficial and deep [21]. A study by Yu et al. reported knee stiffness in 13.84%, varus and valgus deformity in 7.69%, and wound infection in 3.07% of cases [22]. Polat et al. reported 5.7% superficial wound infection and 3.8% deep infection [23]. Shekhar et al. reported 5.6% superficial infection. 5.6% soft-tissue debridement. 3.7% deep venous thrombosis, 3.7% non-union, and 3.7% delayed union [24]. Ravikumar et al. reported superficial infection in 10% and deep infections in 6.6% [25]. Rohra et al. reported knee stiffness in 8.8% and superficial wound infection in 5.8% [13]. Similar post-operative complications were reported in the present study such as implant irritation in 8.33%, deep venous thrombosis (5.55%), superficial infection (5.55%), soft-tissue debridement (5.55%), knee stiffness (5.55%), delayed union (2.78%), and non-union (2.78%) and varus or valgus deformity was observed equally in 2.78% (Table 2).

In the present study, functional outcome assessed by Oxford Knee Society score showed both excellent and good outcomes in 91.67% of cases cumulatively. Findings were less than Khatri *et al.* (93.7%) and Rohra *et al.* (94.1%) and similar to the other study findings (Table 5). Khatri *et al.* reported that cases with superficial and deep infections were reported low Oxford Knee Society score than cases without infection [14].

Assessment of radiological outcome by modified Rasmussen assessment criteria reported excellent and good outcome in 80.48% of

# Table 2: Associated complications observed during post-operative follow-up

Complications	Total cases	
	Frequency	Percentage
Without complications	20	55.55
Implant irritation	03	8.33
Deep venous thrombosis	02	5.55
Superficial infection	02	5.55
Soft-tissue debridement	02	5.55
Delayed union	01	2.78
Non-union	01	2.78
Varus or valgus deformity	01	2.78
Knee stiffness	02	5.55

Table 3: Functional outcome assessed by Oxford Knee Society
score

Outcome	Frequency (%	
Excellent	20 (55.55)	
Good	13 (36.12)	
Fair	02 (5.55)	
Poor	01 (2.78)	

#### Table 4: Clinical and radiological outcome of study participants

Grading	Clinical outcome (%)	Radiological outcome (%)
Excellent	12 (33.33)	06 (16.6)
Good	16 (44.44)	23 (63.88)
Fair	05 (13.88)	04 (11.11)
Poor	03 (8.33)	03 (8.33)

Table 5: Comparison of function outcome status Oxford Knee Society score

Author and year	Functional outcome by Oxford Knee Society score			
	Excellent (%)	Good (%)	Fair (%)	Poor (%)
Present study	55.55	36.12	5.55	2.78
Khatri <i>et al.</i> , 2014 [14]	83	10.7	4.6	1.5
Rohra et al., 2016 [13]	70.58	23.52	2.94	2.94
Jagdev et al., 2017 [17]	65.21	26.08	8.71	0
Ravikumar <i>et al.</i> , 2018 [25]	40	43.3	10	6.7
Polat et al., 2019 [23]	73.1	13.5	7.7	5.8

Table 6: Comparison of radiological outcome assessed by modified Rasmussen criteria

Author and year	Radiological outcome	Radiological outcome by modified Rasmussen criteria			
	Excellent (%)	Good (%)	Fair (%)	Poor (%)	
Present study	16.6	63.88	11.11	8.33	
Rohra et al., 2016 [13]	32.35	61.76	5.88	0	
Ravikumar <i>et al.</i> , 2018 [25]	30	53.3	16.7	0	
Mecharla et al., 2018 [26]	33.33	50	10	6.67	
Paleti et al., 2019 [27]	12.5	67.5	12.5	7.5	
Angelo et al., 2022 [18]	24.56	61.40	12.28	1.75	
Shekhar et al., 2022 [24]	53.8	33.3	12.9	0	

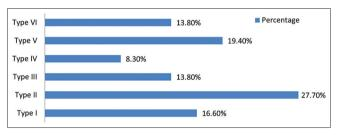

Graph 1: Distribution of cases according to Schatzker staging system

cases. The findings were higher than Paleti *et al.* (80%) and lower than other study findings (Table 6).

In the present study, assessment of clinical outcome by modified Rasmussen assessment criteria reported excellent outcome in 33.33%, good in 44.44%, fair in 13.88%, and poor in 8.33% (Table 4). Sekhar *et al.* reported excellent clinical outcome in 64.8% and good in 35.2% of cases [24]. Paleti *et al.* reported excellent outcome in 47.5%, good in 40%, fair in 7.5%, and poor in 5% of cases [27].

Khatri *et al.* concluded that open reduction and internal fixation has excellent outcome for appropriately selected type V and type VI tibial fractures [14]. Similarly, open reduction and internal fixation by plate osteosynthesis of closed tibial plateau fractures has remarkable radiological and functional outcome with minimal soft-tissue infection [25]. Rohra *et al.* stated that management of high-energy tibial plateau fractures by open reduction and internal fixation gained excellent to good functional outcome with minimal soft-tissue complications [13]. Oh *et al.* reported excellent outcome in 91% of cases managed with open reduction and internal fixation [28]. The present study has limitations in terms of short post-operative follow-up, lack of comparison group, and limited to minimal number of participants. Further long-term follow-up studies are required with multiple methods comparison.

### CONCLUSION

The post-operative functional, clinical, and radiological outcomes indicate that open or closed reduction and internal fixation had gained excellent results and is effective modalities in the management of tibial plateau fractures.

# AUTHORS' CONTRIBUTIONS

Conceptualization, data acquisition, data analysis and interpretation, manuscript preparation, revision of manuscript, and approval of final version of manuscript: Dr. M. Lakshmi Narayana and Dr. K. Nagaraju.

# **CONFLICTS OF INTEREST**

Nil.

# AUTHORS' FUNDING

Nil.

#### REFERENCES

- Kawoosa AA, Mantoo SA, Ali N, Dar GN. Clinico-radiological results of tibial bicondylar fractures managed with Ilizarov technique with or without minimal internal fixation. Malays Orthop J 2022;16:18-27. doi: 10.5704/MOJ.2203.004, PMID 35519521
- Elsoe R, Larsen P, Nielsen NP, Swenne J, Rasmussen S, Ostgaard SE. Population-based epidemiology of tibial plateau fractures. Orthopedics 2015;38:e780-6. doi: 10.3928/01477447-20150902-55, PMID 26375535
- Kumar G, Peterson N, Narayan B. Bicondylar tibial fractures: Internal or external fixation? Indian J Orthop 2011;45:116-24. doi: 10.4103/0019-5413.77130, PMID 21430865
- Koval KJ, Helfet DL. Tibial plateau fractures-evaluation and treatment. J Am Acad Orthop Surg 1995;3:86-94. doi: 10.5435/00124635-199503000-00004, PMID 10790657
- Chang H, Zhu Y, Zheng Z, Chen W, Zhao S, Zhang Y, *et al.* Metaanalysis shows that highly comminuted bicondylar tibial plateau fractures treated by single lateral locking plate give similar outcomes as dual plate fixation. Int Orthop 2016;40:2129-41. doi: 10.1007/s00264-016-3157-8, PMID 27008456
- Nikolaou VS, Tan HB, Haidukewych G, Kanakaris N, Giannoudis PV. Proximal tibial fractures: Early experience using polyaxial lockingplate technology. Int Orthop 2011;35:1215-21. doi: 10.1007/s00264-010-1153-y
- Manidakis N, Dosani A, Dimitriou R, Stengel D, Matthews S, Giannoudis P. Tibial plateau fractures: Functional outcome and incidence of osteoarthritis in 125 cases. Int Orthop 2010;34:565-70. doi: 10.1007/s00264-009-0790-5, PMID 19440710
- Prasad GT, Kumar TS, Kumar RK, Murthy GK, Sundaram N. Functional outcome of schatzker Type V and VI tibial plateau fractures treated with dual plates. Indian J Orthop 2013;47:188-94. doi: 10.4103/0019-5413.108915, PMID 23682182
- 9. Lee TC, Huang HT, Lin YC, Chen CH, Cheng YM, Chen JC. Bicondylar tibial plateau fracture treated by open reduction and fixation

with unilateral locked plating. Kaohsiung J Med Sci 2013;29:568-77. doi: 10.1016/j.kjms.2013.01.006, PMID 24099112

- Chin TY, Bardana D, Bailey M, Williamson OD, Miller R, Edwards ER, et al. Functional outcome of tibial plateau fractures treated with the fine-wire fixator. Injury 2005;36:1467-75. doi: 10.1016/j. injury.2005.05.008, PMID 16243333
- Watson JJ, Wiss AD. Rockwood and Green's Fractures in Adults: Fractures of the Proximal Tibia and Fibula. Bucholz RW, Heckman JD, editors. 5<sup>th</sup> ed., Vol. 2. Philadelphia: Lip-pincott Williams and Wilkins; 2001. p. 1799-839.
- Goh GS, Bin Abd Razak HR, Tay DK, Lo NN, Yeo SJ. Early postoperative oxford knee score and knee society score predict patient satisfaction 2 years after total knee arthroplasty. Arch Orthop Trauma Surg 2021;141:129-37. doi: 10.1007/s00402-020-03612-2, PMID 33044708
- Rohra N, Suri HS, Gangrade K. Functional and radiological outcome of schatzker Type V and VI tibial plateau fracture treatment with dual plates with minimum 3 years follow-up: A prospective study. J Clin Diagn Res 2016;10:RC05-10. doi: 10.7860/JCDR/2016/18732.7855, PMID 27437315
- 14. Khatri K, Lakhotia D, Sharma V, Kiran Kumar GN, Sharma G, Farooque K. Functional evaluation in high energy (schatzker Type V and Type VI) tibial plateau fractures treated by open reduction and internal fixation. Int Sch Res Notices 2014;2014:589538. doi: 10.1155/2014/589538, PMID 27379323
- Wenger D, Petersson K, Rogmark C. Patient-related outcomes after proximal tibial fractures. Int Orthop 2018;42:2925-31. doi: 10.1007/ s00264-018-3920-0, PMID 29627849
- 16. Jagdev SS, Pathak SK, Salunke A, Maheshwari P, Ughareja P, Shah S. Functional outcome of schatzker Type V and VI tibial plateau fractures managed with open reduction internal fixation using dual plates. Int J Res Orthop 2017;3:961-5. doi: 10.18203/issn.2455-4510. IntJResOrthop20173215
- Prat-Fabregat S, Camacho-Carrasco P. Treatment strategy for tibial plateau fractures: An update. EFORT Open Rev 2016;1:225-32. doi: 10.1302/2058-5241.1.000031, PMID 28461952
- Vasiliadis AV, Poutoglidou F, Metaxiotis D, Mpeletsiotis A. Mid-term radiological and functional outcomes of bicondylar tibial plateau fractures managed with open reduction and internal fixation using dual

plates. Sultan Qaboos Univ Med J 2022;22:51-7.

- Ahearn N, Oppy A, Halliday R, Rowett-Harris J, Morris SA, Chesser TJ, et al. The outcome following fixation of bicondylar tibial plateau fractures. Bone Joint J 2014;96-B:956-62. doi: 10.1302/0301-620X.96B7.32837, PMID 24986951
- Canadian Orthopaedic Trauma Society. Open reduction and internal fixation compared with circular fixator application for bicondylar tibial plateau fractures. Results of a multicenter, prospective, randomized clinical trial. J Bone Joint Surg Am 2006;88:2613-23. doi: 10.2106/ JBJS.E.01416, PMID 17142411
- Ochen Y, Peek J, McTague MF, Weaver MJ, van der Velde D, Houwert RM, *et al.* Long-term outcomes after open reduction and internal fixation of bicondylar tibial plateau fractures. Injury 2020;51:1097-102. doi: 10.1016/j.injury.2020.03.003, PMID 32147141
- 22. Yu Z, Zheng L, Zhang Y, Li J, Ma B. Functional and radiological evaluations of high-energy tibial plateau fractures treated with double-buttress plate fixation. Eur J Med Res 2009;14:200-5. doi: 10.1186/2047-783x-14-5-200, PMID 19541576
- Polat B, Gurpinar T, Polat AE, Ozturkmen Y. Factors influencing the functional outcomes of tibia plateau fractures after surgical fixation. Niger J Clin Pract 2019;22:1715-21. doi: 10.4103/njcp.njcp\_432\_18, PMID 31793479
- Shekhar S, Pranjal A. Clinical and radiological evaluation of proximal tibia fracture fixed with variable angle proximal tibial interlocking plate: A prospective observational study. J Orthop Dis Traumatol 2022;5:8-13. doi: 10.4103/jodp.jodp\_22\_21
- Rajappan R, Ravikumar V, Suhail AP. Functional outcome of tibial plateau fractures, schatzker Type V and VI treated surgically with plate osteosynthesis. Natl J Clin Orthop 2018;2:35-46.
- Mecharla SS, Poduri VR, Paka VK. A study of surgical management of tibial condylar fractures. Med Pulse Int J Orthop 2018;5:13-5.
- Paleti ST, Kumar RN. Assessing the functional and radiological outcome in surgically treated closed tibial plateau fractures in adults: A case series of 40 cases. Int J Orthop Sci 2019;5:472-6. doi: 10.22271/ ortho.2019.v5.ili.82
- Oh CW, Oh JK, Kyung HS, Jeon IH, Park BC, Min WK, et al. Double plating of unstable proximal tibial fractures using minimally invasive percutaneous osteosynthesis technique. Acta Orthop 2006;77:524-30. doi: 10.1080/17453670610012548, PMID 16819697