ASIAN JOURNAL OF PHARMACEUTICAL AND CLINICAL RESEARCH



CONCURRENT OCCURRENCE OF PERIAMPULLARY DISTAL CHOLANGIOCARCINOMA AND MUCINOUS CYSTADENOCARCINOMA OF THE OVARY: A RARE CASE REPORT

BHAVYA KATARIA*

Department of Radiodiagnosis, RML Hospital, New Delhi, India. *Corresponding author: Bhavya Kataria; Email: nono_5333@yahoo.co.in

Received: 20 November 2023, Revised and Accepted: 02 January 2024

ABSTRACT

In this case report, the clinical characteristics, diagnostic approach, and outcome of a patient with coexisting periampullary distal cholangiocarcinoma and mucinous cystadenocarcinoma of the ovary were described. This case underscores the importance of considering rare tumor combinations and highlights the diagnostic challenges and limited treatment options in such cases.

Keywords: Periampullary cholangiocarcinoma, Mucinous cystadenocarcinoma, Ovary, Concurrent malignancies.

© 2024 The Authors. Published by Innovare Academic Sciences Pvt Ltd. This is an open access article under the CC BY license (http://creativecommons.org/licenses/by/4.0/) DOI: http://dx.doi.org/10.22159/ajpcr.2024v17i4.50278. Journal homepage: https://innovareacademics.in/journals/index.php/ajpcr

INTRODUCTION

Primary bilateral ovarian involvement occurs as the most common neoplasms. For invasive micropapillary serous carcinoma, bilaterality seems to be more prevalent with about 80-90% [1]. Cystadenocarcinoma signifies an infrequent entity, accounting for approximately 20% of all periampullary cancers [2]. However, insufficient literature exist concerning the ideal therapeutic approach for this carcinoma because of rarity, and physicians frequently encounter significant difficulties in the management of these malignancies. The coexistence of multiple primary malignancies in a single patient is a rare occurrence, often posing diagnostic and therapeutic challenges. In this case report, we aim to present the clinical characteristics, diagnostic approach, and outcome of a patient with coexisting periampullary distal cholangiocarcinoma and mucinous cystadenocarcinoma of the ovary. By highlighting this rare occurrence, we hope to contribute to the existing literature and raise awareness among clinicians about the potential coexistence of these malignancies, which may have implications for diagnostic evaluation and treatment planning.

CASE PRESENTATION

A 62-year-old female presented with severe abdominal pain, abdominal fullness, and yellowish discoloration of the skin. Clinical examination revealed that a palpable, thrill, and ascitic fluid was tapped and sent for cytological evaluation. Laboratory investigations showed elevated bilirubin levels (6 mg %), raised alkaline phosphatase levels (1000 U/L), and increased Cancer antigen 125 (CA-125) levels (120,000 u/L). Ascitic fluid analysis revealed malignant cells.

Ultrasonography revealed an ill-defined heteroechoic mass lesion in the periampullary region extending to the perihilar region, with non-visualization of common bile duct (CBD) separately. Another well-defined septatedmultiloculated mass lesion with eccentric component was noted in the right adnexa with gross ascites with nonvisualization of the right ovary separately. Possibility of rare occurrence of periampullary mass with ovarian mass was considered and contrastenhanced computed tomography (CECT) was advised.

CECT revealed a well-defined soft-tissue mass in the periampullary location with involvement of the extrahepatic CBD measuring approximately 4.6×3.7×8.4 cm in size. The mass was seen to extend till the perihilar region at the level of confluence of the intrahepatic biliary radicles along with invasion of the proximal right intrahepatic biliary radicle. The mass was also involving the second part of the duodenum

and the head of the pancreas. CECT also showed a well-defined multiloculated cystic mass with eccentric solid component and nodular peripherally enhancing wall and thin enhancing internal septae in the right adnexa with gross ascites.

Biopsy of adnexal lesion confirmed mucinous cystadenocarcinoma and biopsy of the periampullary tumor showed cholangiocarcinoma. Endometrial biopsy showed hyperplastic cells, ruling out neoplasia.

A rare diagnosis of periampullary distal cholangiocarcinoma (Modified Bismuth Collete classification Type IIIa) with co-existing mucinous cystadenocarcinoma of the ovary (Stage Ic) was made (Figs. 1-3).

Management and outcome

Chemotherapy was initiated for the patient in March 2021. However, despite treatment, the patient's condition deteriorated, and she passed away in May 2021.

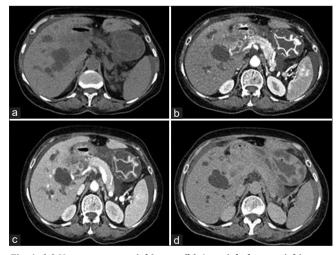

Fig. 1: (a) Non-contrast axial image (b) Arterial phase axial image (c) Venous phase axial image (d) Delayed phase axial image. A well-defined heterogenously enhancing soft tissue attenuation mass noted in the periampullary region with involvement of the extrahepatic common bile duct. The mass is causing gross upstream central and peripheral dilatation of the left and the right biliary radicles

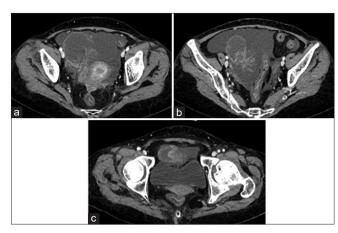

Fig. 2: (a-c) Venous phase axial images of the adnexa: The right adnexa shows a well-defined multiloculated cystic mass with eccentric solid component within. The mass shows multiple thin enhancing septa within and peripheral nodular wall enhancement. Gross ascites is noted in the pelvis and the peritoneal cavity

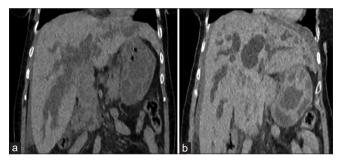

Fig. 3: Coronal images (a) non-contrast; (b) Delayed images acquired at 20 min, on delayed images, the mass shows more uniform enhancement as compared to the venous phase images

DISCUSSION

The coexistence of periampullary distal cholangiocarcinoma and mucinous cystadenocarcinoma of the ovary is an extremely rare finding. Periampullary cholangiocarcinoma accounts for approximately 6-10% of all cases of biliary tract malignancies and is associated with poor prognosis [3,4]. On the other hand, mucinous cystadenocarcinoma is a subtype of ovarian cancer characterized by the presence of mucin-producing epithelial cells. It represents approximately 10-15% of all ovarian malignancies and is often diagnosed at an advanced stage [5,6]. There are only a few reported cases in the medical literature that document the simultaneous presence of these two distinct malignancies. In a case report published by Lee *et al.* ovarian masses with metastatic adenocarcinoma originating from carcinoma of choledochal cyst has been reported [7].

Another case study by Khangura *et al.* documented a similar rare occurrence. The authors reported a case of a 76-year-old woman with final pathology results yielded a well-differentiated mucinous adenocarcinoma consistent with metastasis from a primary cholangiocarcinoma. The

study discussed the diagnostic challenges posed by this combination of malignancies [8].

Both tumors are known to have different anatomical origins and do not commonly metastasize to these respective locations. The etiology and pathogenesis of this concurrent occurrence remain unclear, possibly involving shared risk factors or genetic predisposition. This case underscores the importance of considering rare tumor combinations and highlights the diagnostic challenges and limited treatment options in such cases.

CONCLUSION

This case emphasizes the need for heightened awareness of unusual tumor combinations and the significance of interdisciplinary collaboration in the management of complex malignancies. Further research is warranted to elucidate the underlying mechanisms and explore potential therapeutic strategies for similar cases.

AUTHORS CONTRIBUTION

Dr. Bhavya Kataria involved in manuscript writing, editing and submitting to the journal.

CONFLICTS OF INTERESTS

Nil.

AUTHORS FUNDING

Nil.

REFERENCES

- Vang R, Shih IM, Kurman RJ. Ovarian low-grade and high-grade serous carcinoma: Pathogenesis, clinicopathologic and molecular biologic features, and diagnostic problems. Adv Anat Pathol. 2009;16(5):267-82. doi: 10.1097/PAP.0b013e3181b4fffa, PMID 19700937
- Rizzo A, Dadduzio V, Lombardi L, Ricci AD, Gadaleta-Caldarola G. Ampullary carcinoma: An overview of a rare entity and discussion of current and future therapeutic challenges. Curr Oncol. 2021;28(5):3393-402. doi: 10.3390/curroncol28050293, PMID 34590592
- Amin MB, Greene FL, Edge SB, Compton CC, Gershenwald JE, Brookland RK, *et al.* AJCC cancer staging manual: Continuing to build a bridge from a population-based to a more "personalized" approach to cancer staging. CA Cancer J Clin. 2017;67(2):93-9. doi: 10.3322/ caac.21388, PMID 28094848
- Chandrasegaram MD, Gill AJ, Samra J, Price T, Chen J, Fawcett J, et al. Ampullary cancer of intestinal origin and duodenal cancer-A logical clinical and therapeutic subgroup in periampullary cancer. World J Gastrointest Oncol. 2017;9(10):407-15. doi: 10.4251/wjgo.v9.i10.407, PMID 29085567
- Höhn AK, Brambs CE, Hiller GG, May D, Schmoeckel E, Horn LC. 2020 WHO classification of female genital tumors. Geburtshilfe Frauenheilkd. 2021;81(10):1145-53. doi: 10.1055/a-1545-4279, PMID 34629493
- Tan DS, Agarwal R, Kaye SB. Mechanisms of transcoelomic metastasis in ovarian cancer. Lancet Oncol. 2006;7(11):925-34. doi: 10.1016/ S1470-2045(06)70939-1, PMID 17081918
- Lee SE, Choi YS, Kim MK, Oh HC, Do JH. Bilateral ovarian metastasis from distal common bile duct carcinoma developing after choledochal cyst excision. Korean J Hepatobiliary Pancreat Surg. 2015;19(2):75-7. doi: 10.14701/kjhbps.2015.19.2.75, PMID 26155281
- KhanguraD, StefanoviciC, BrahmaniaM, MoffattD. Cholangiocarcinoma masquerading as an ovarian tumour. Can J Gastroenterol. 2013;27(2):72. doi: 10.1155/2013/159254, PMID 23472240